RESEARCH ARTICLE

The Prevalence of Calcifications at the Origin of the Extensor Carpi Radialis Brevis Increases with Age

Matthew Tarabochia, BSc¹; Stein J. Janssen, MD¹; Paul T. Ogink, MD¹; David Ring, MD, PhD²; Neal C. Chen, MD¹

Research performed at Massachusetts General Hospital, Boston, MA, USA

Received: 20 May 2018

Accepted: 23 February 2019

Abstract

Background: Enthesopathy of the extensor carpi radialis brevis origin [eECRB] is a common idiopathic, noninflammatory disease of middle age that is characterized by excess glycosaminoglycan production and frequently associated with radiographic calcification of its origin. The purpose of our study was to assess the relationship of calcification of the ECRB and advancing age.

Methods: We included 28,563 patients who received an elbow radiograph and assessed the relationship of calcifications of the ECRB identified on radiograph reports with patient age, sex, race, affected side, and ordering indication using multivariable logistic regression.

Results: Calcifications of the ECRB were independently associated with age (OR:1.04; P<0.001); radiographs ordered for atraumatic pain (OR2.6; P<0.001) or lateral epicondylitis (OR5.5; P<0.001); and Hispanic ethnicity (OR1.5; P<0.001) and less likely to be found at the left side (OR0.68; P<0.001). Similarly, incidental calcifications of the ECRB, those on radiographs not ordered for atraumatic pain or lateral epicondylitis, were independently associated with age (OR1.03; P<0.001) and Hispanic ethnicity (OR1.5; P<0.024) and less likely to be found on the left (OR0.71; P<0.001).

Conclusion: We observed that about nine percent of people have ECRB calcification by the time they are in their sixth decade of life and calcifications persist in the absence of symptoms which supports the idea that eECRB is a common, self-limited diagnosis of middle age.

Level of evidence: II

Keywords: Calcification, Enthesopathy, Extensor carpi radialis brevis, Lateral epicondyle, Lateral epicondylitis, Radiograph, Prevalence, Tennis elbow

Introduction

Tennis elbow and lateral epicondylitis are two common terms that refer to enthesopathy of the extensor carpi radialis brevis origin (eECRB). eECRB is an idiopathic, non-inflammatory disease that presents with pain over the lateral elbow. The condition occurs primarily in patients 35 to 54 years of age and is self-limited (1-4). On histology eECRB is characterized by excess glycosaminoglycan production (mucoid

Corresponding Author: Stein J. Janssen, Hand Service, Department of Orthopedic Surgery, Massachusetts General Hospital, Massachusetts, Boston, USA Email: steinjanssen@gmail.com degeneration) (5-7). Calcification of the extensor carpi radialis brevis [ECRB] origin at the lateral epicondyle is common with eECRB and these calcifications might be permanent (5, 8-11).

Given that eECRB is common and often associated with calcifications, radiographic calcification of the extensor carpi radialis brevis (ECRB) might be expected to accumulate with age. In this sense the prevalence of



THE ONLINE VERSION OF THIS ARTICLE ABJS.MUMS.AC.IR

Arch Bone Jt Surg. 2020; 8(1): 21-26. Doi: 10.22038/abjs.2019.31558.1823

http://abjs.mums.ac.ir

calcification of the ECRB origin with age may serve as a surrogate for the cumulative lifetime prevalence of eECRB.

Our study tested the primary null hypothesis: the prevalence of ECRB calcifications is not associated with age accounting for other factors. Secondarily, we tested the null hypothesis: the prevalence of incidental calcifications of the ECRB is not related to age accounting for other factors.

Materials and Methods

Study design and population

After obtaining IRB approval, we searched the patient data registry of two tertiary care hospitals for all patients who had an elbow radiograph with at least two views (CPT codes 73070 and 73080) between January 1, 2005 and January 1, 2015. We included every patient greater than 18 years old who received an elbow radiograph at one of the two institutions. All patients with cancelled radiographs, radiographs completed at an outside institution, incomplete radiograph reports or radiographs ordered for a clinical mass or malignancy were excluded. All 28,563 eligible patients were included in this study. We only included the first elbow radiograph report for each patient to comply with the statistical assumption of independence.

Outcomes

primary outcome Our measure was calcific enthesopathy around the lateral epicondyle. We searched the first elbow radiograph report of every eligible patient for mention of calcifications, enthesopathy, the lateral epicondyle or the common extensor tendon, including synonyms and common misspellings: 4,983 (17%) reports were flagged and 1,236 (4.3%) of these patients had probable calcifications or changes at the lateral epicondyle not likely caused by trauma, inflammatory diseases, and/ or arthritis. We then manually reviewed the complete report text of all 1,236 patients with probable changes in the extensor tendon and found that 958 patients had an impression of calcification of the extensor tendon, 220 had findings consistent with calcifications of the extensor tendon, and 58 did not have calcifications within the extensor tendon. To assess the accuracy of our text search we randomly sampled 100 patients identified as not having calcifications of the extensor tendon at the lateral epicondyle and manually reviewed the report text for each patient. None of the 100 patient reports we reviewed had mention of extensor tendon calcification within their reports. To assess the accuracy of the radiology reports, two research fellows reviewed the elbow radiographs of 100 randomly selected patients with reported calcifications of the ECRB and 100 patients without reported calcifications. Of the 100 patients with calcifications in their report, 81 patients had calcifications about the lateral epicondyle on their radiograph. Of the 100 without calcifications noted in the report text, 8 patients had calcifications on their radiographs.

Our secondary outcome measure was incidental

THE PREVALENCE OF ECRB CALCIFICATIONS

(i.e. non-symptomatic) common extensor tendon calcifications, which included all radiographs not ordered to assess lateral epicondylitis or atraumatic elbow pain.

Our explanatory variables were age as a continuous variable, and sex, race, affected side, and the primary ordering indication for the radiograph as categorical variables. We identified patient age, sex, and race from the medical record and extracted the indication from the radiology report text.

The primary ordering indication for an elbow radiograph was determined by searching the "indications" section of each elbow radiograph report. When the primary ordering indication was unclear (n = 36), the indication was manually reviewed. We identified patients who had an indication of lateral epicondylitis or atraumatic elbow pain to determine which calcifications were incidental or asymptomatic. We included patients with primary ordering indications of arthritis, tendinopathies, other painful conditions or isolated stiffness and/or swelling in a group called atraumatic pain. There were 16,564 (58%) radiographs ordered to assess trauma or followup of a surgery for trauma; 10,154 (36%) radiographs were ordered to assess atraumatic elbow pain; 949 (3.3%) radiographs did not have an ordering indication in the report, 522 (1.8%) were ordered for lateral epicondylitis or a synonym; and 374 (1.3%) radiographs were ordered for a diagnosis that did not fit into another category, e.g. – foreign body, evaluation of dialysis fistula, neuropathy [Table 1].

Statistical analysis

We report frequencies with percentages for categorical variables and mean with standard deviation (SD) for continuous variables.

We used multivariable logistic regression analysis to assess the association between each explanatory variable and the response variables while adjusting for potential confounding. We report the odds ratio (OR), standard error (SE), and p-value for the regression analyses; a two-tailed p-value below 0.05 is considered significant.

Baseline characteristics

The eligible patients averaged 50 (SD=18) years of age; 52% were men; and 75% were white. Radiology reports addressed the right elbow in 13,568 (48%) patients, the left elbow in 12,716 (45%) patients, and in 2,279 (8%) patients the report did not identify a side or described bilateral elbows. The most common ordering indication was trauma [Table 1]. Symptomatic and incidental calcifications peaked in prevalence when patients were 60 to 80 years of age. In our study population, 1,178 of 28,563 patients (4.1%, 95% confidence interval [95% CI], 3.9 - 4.4) had elbow radiograph reports describing elbow calcifications within the extensor tendon. When we excluded all patients with radiographs ordered for lateral epicondylitis or atraumatic pain (37% [10,676 out of 28,563]) we found that 486 of 17,887 patients had incidental extensor tendon calcifications identified on radiograph (2.7%, 95% CI, 2.5 – 3.0; Table 2).

ble 1. Baseline characteristics	n = 28,563
	Mean (SD)
Age	50 (18)
	n (%)
Patients with no calcifications at the lateral epicondyle	27,385 (96)
Patients with calcifications at the lateral epicondyle	1,178 (4.1)
Indication*	
Trauma	16,564 (58)
Atraumatic pain*	10,154 (36)
No indication	949 (3.3)
Lateral epicondylitis	522 (1.8)
Other	374 (1.3)
Sex	
Men	14,757 (52)
Women	13,806 (48)
Race	
White	21,290 (75)
Hispanic	2,072 (7.3)
Black	2,028 (7.1)
Unknown	1,308 (4.6)
Other	1,004 (3.5)
Asian	829 (2.9)
Native American	32 (0.11)
Affected Side	
Right	13,568 (48)
Left	12,716 (45)
Not specified	2,279 (8.0)

THE PREVALENCE OF ECRB CALCIFICATIONS

*Atraumatic pain includes all radiographs ordered for elbow pain, painful conditions and/or stiffness and swelling.

Table 2. Prevalence of calcifications of the ECRB	with age.							· · · · · ·		
Age (years)	10 - 20	20 - 30	30 - 40	40 - 50	50 - 60	60 - 70	70 - 80	80 - 90	90 +	0 - 90
Calcifications (%)	0.00	0.37	0.80	3.5	5.8	8.7	6.4	5.6	4.2	4.1
Incidental calcifications* (%)	0.00	0.30	0.59	2.1	3.9	5.6	5.0	4.5	3.2	2.7

* Incidental calcifications are defined as calcifications at the lateral epicondyle in the absence of atraumatic pain or lateral epicondylitis as an ordering indication; all patients with atraumatic pain or lateral epicondylitis were therefore excluded from these analyses.

Results

Age (OR 1.04; P < 0.001; 4% increase in likelihood per year over age 18); radiographs ordered for atraumatic pain (OR 2.6; P < 0.001) or lateral epicondylitis (OR 5.5; P < 0.001); and Hispanic ethnicity (OR 1.5; P < 0.001) were independently associated with calcifications of the ECRB. The left elbow (OR 0.68; P < 0.001) was less likely to have calcifications of the ECRB [Table 3 and Figure 1].

Age (OR 1.03; P<0.001; 3% increase in likelihood per year over age 18) and Hispanic ethnicity (OR 1.5; P<0.024) were independently associated with incidental calcifications of the ECRB. Incidental calcifications were less likely to be found in the left ECRB (OR 0.71; P<0.001; Table 3 and Figure 1).

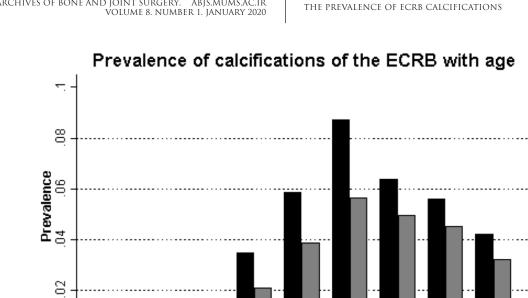

ABIS.MUMS.AC.IR

30-40

Calcifications

20-30

40-50

Figure 1. Prevalence of calcification of the extensor carpi radialis brevis and incidental calcifications of the extensor carpi radialis brevis versus age.

50-60

70-80

Incidental calcifications

80-90

60-70

Discussion

Calcifications about the lateral epicondyle are associated with eECRB and thought to be permanent (5, 8-11). The prevalence of calcification on elbow radiograph may reflect the cumulative lifetime incidence of clinical eECRB. We found that each year of age increases the odds of having ECRB calcifications. We also found that calcifications are more common on the right lateral epicondyle and in people of Hispanic ethnicity.

10-20

THE ARCHIVES OF BONE AND JOINT SURGERY.

study has certain limitations. First, Our our retrospective cohort study design can only identify a relationship between age and calcification; it cannot address the specific cause of calcification. Second, we relied on reports written by the radiologists at the two institutions we reviewed. In the reports we reviewed, the calcifications of the ECRB were not systematically described with the same language as all radiologists from our two institutions were included. To ensure we captured all reports mentioning calcification of the ECRB, we included search terms for calcification or the ECRB and all synonyms and any common misspellings.

Third, we relied on searching report texts to identify the affected side and radiograph ordering indication. Based on manual review of the identified reports we are confident our search terms accurately identified indication and the affected side listed in the reports. However, we believe our estimate of incidental calcifications is conservative because we excluded all patients with atraumatic pain or epicondylitis as an indication. The one-word ordering indication "pain" was very common and we had no way of knowing what part of the elbow the ordering provider referred to so we assumed all radiographs ordered for "pain" could represent eECRB. This may have led to exclusion of patients with symptomatic medial epicondylitis or ulnar neuropathy with incidental calcific enthesopathy. Fourth, we relied on radiologists reporting calcifications in each radiograph and there may be inter-radiologist variability of which we are unaware. The text descriptions were reasonably accurate on manual review of the radiographs, but there is some degree of error introduced by variation of radiographic interpretation. Some radiologists may omit commenting on calcifications which would decrease the prevalence. In addition, when double-checking radiographs, we used a different software system to view the DICOM images than the radiologists. It is possible that the radiologists were able to see calcifications that we could not see because they had a superior DICOM viewing platform. We do not anticipate that any over or under call would be significantly different than other institutions and or bias the prevalence based on age, side, race or ordering indication. Fifth, there may be differences in the quality of the radiographs read by radiologist in this study as our cohort includes patients who received radiographs over a ten-year period. Sixth, the majority of our cohort was white and lived in the Northeastern United States and therefore these results might not be generalizable to all populations or geographical regions. However, these limitations are counterbalanced by the number of

90+

THE PREVALENCE OF ECRB CALCIFICATIONS

	All	ordering indications (n = 28,563)			Incidental calcification (n = 17,887)	S**	
	N	Iultivariate Analysis		Multivariate Analysis			
	Odds ratio	Standard Error	P-value	Odds ratio	Standard Error	P-value	
Age	1.04	0.0018	< 0.001	1.03	0.0025	< 0.001	
Indication							
Trauma	ref.	ref.	ref.	ref.	ref.	ref.	
Atraumatic pain*	2.6	0.17	< 0.001	n/a	n/a	n/a	
No indication	1.0	0.21	0.96	1.01	0.21	0.98	
Lateral epicondylitis	5.5	0.80	< 0.001	n/a	n/a	n/a	
Other	1.3	0.41	0.38	1.3	0.40	0.43	
Sex							
Women	ref.	ref.	ref.	ref.	ref.	ref.	
Men	0.96	0.059	0.49	1.02	0.097	0.84	
Race							
White	ref.	ref.	ref.	ref.	ref.	ref.	
Black	0.93	0.12	0.59	0.95	0.19	0.80	
Hispanic	1.5	0.18	< 0.001	1.5	0.27	0.024	
Asian	1.0	0.20	0.93	1.5	0.39	0.14	
Native American	2.0	1.5	0.35	2.6	2.7	0.37	
Other	0.97	0.19	0.89	0.96	0.29	0.88	
Unknown	1.0	0.15	0.80	1.0	0.22	0.93	
Affected Side							
Right	ref.	ref.	ref.	ref.	ref.	ref.	
Left	0.68	0.044	< 0.001	0.71	0.069	< 0.001	
Not specified	0.96	0.10	0.70	0.90	0.16	0.56	

ref. = reference group. n/a = not applicable.

*Atraumatic pain includes all radiographs ordered for elbow pain, painful conditions and/or stiffness and swelling.

** Incidental calcifications are defined as calcifications at the lateral epicondyle in the absence of atraumatic pain or lateral epicondylitis as an ordering indication; all patients with atraumatic pain or lateral epicondylitis were therefore excluded from these analyses.

patients in our research database. The large number of patients, radiologists, and institutions mitigates variation of radiographic interpretation and reporting. In addition, the large number of patients allows for a more robust statistical analysis than studies with smaller patient cohorts.

We found all calcifications of the ECRB were predicted by advancing age, the right elbow and Hispanic ethnicity. Previous studies were set up to suggest that calcifications of the ECRB are related to symptomatic eECRB. For instance, Edelson et al documented calcification on CT scans in 3 of 20 patients with no elbow symptoms and 6 of 10 patients with long-standing elbow symptoms (P=0.003), but there was no difference in patients with symptoms for less than one year (P=0.73) (9). Similarly, Levin et al compared ultrasound images of 25 elbows with symptoms of eECRB to 32 asymptomatic elbows and found calcifications of the common extensor tendons (OR 6.2; P<0.05) and adjacent bone irregularity (OR 4.8; P<0.05) were associated with symptoms. However, patients with symptomatic elbows were significantly older than asymptomatic elbows (10). It is difficult to compare our radiographic prevalences to prevalences based on symptoms such as Hamilton et. al., (twice as common on the right side; similar numbers of men and women) (1) and Owens et al (fewer black patients) (12). In our opinion, the racial findings are likely spurious because most of the patients were white.

Secondarily we found that incidental calcifications of the ECRB were predicted by advancing age, the

right elbow and Hispanic ethnicity. The association of age with calcification supports the theory that the pathophysiological changes persist and accumulate in aging populations even as the symptoms resolve [Table 2 and Figure 1]. This is supported by other studies of the extensor tendon. Zeisig et al who found persistent changes in 13 of 20 sonograms of the extensor origin after resolution of symptoms (11). Jaén-Díaz examined the common extensor tendon using ultrasound in 240 patients and noted that 48% with changes remembered symptoms consistent with eECRB compared to 2% in patients with normal elbows (*P*<0.001) (13). Van Leeuwen et al studied MRI signal changes of the ECRB and found that age was independently associated with ECRB enthesopathy (OR 1.04; P<0.001) and that the prevalence of signal changes increases to 16% in patients over age 71 (14). MRI changes are likely more often detected than calcifications and this is probably a more accurate reflection of the prevalence of eECRB.

The observation that about nine percent of the population have calcifications of the ECRB origin by the time they are in their sixth decade of life supports the idea eECRB is a common, self-limited disease of middle age (1, 2, 9, 11, 13). Combined with similar MRI data and the weight of current best evidence, patients can be counseled that evidence to date support the concept that eECRB is common and self-limiting.

Conflicts of interest: One of the authors (DR) certifies

THE PREVALENCE OF ECRB CALCIFICATIONS

that he, or a member of his immediate family, has or may receive payments or benefits, during the study period, an amount less than USD 10,000 from Wright Medical (Memphis, TN, USA); an amount less than USD 10,000 from Skeletal Dynamics (Miami, FL, USA); an amount less than USD 10,000 from Biomet (Warsaw, IN, USA); an amount less than USD 10,000 from AO North America (Paoli, PA, USA); and an amount less than USD 10,000 from AO International (Dubendorf, Switzerland).

Acknowledgements

None.

Matthew Tarabochia BSc¹ Stein J. Janssen MD¹ Paul T. Ogink MD¹ David Ring MD PhD² Neal C. Chen MD¹ 1 Hand Service, Department of Orthopedic Surgery, Massachusetts General Hospital, Massachusetts, Boston, USA 2 Department of Surgery and Perioperative Care Dell

2 Department of Surgery and Perioperative Care, Dell Medical School, The University of Texas at Austin, Austin, Texas, USA

References

- 1. Hamilton PG. The prevalence of humeral epicondylitis: a survey in general practice. J R Coll Gen Pract. 1986; 36(291):464-5.
- 2. Shiri R, Viikari-Juntura É, Varonen H, Heliovaara M. Prevalence and determinants of lateral and medial epicondylitis: a population study. Am J Epidemiol. 2006; 164(11):1065-74.
- 3. Smidt N, Lewis M, Van DER Windt DA, Hay EM, Bouter LM, Croft P. Lateral epicondylitis in general practice: course and prognostic indicators of outcome. J Rheumatol. 2006; 33(10):2053-9.
- 4. Walker-Bone K, Palmer KT, Reading I, Coggon D, Cooper C. Prevalence and impact of musculoskeletal disorders of the upper limb in the general population. Arthritis Rheum. 2004; 51(4):642-51.
- 5. Chard MD, Cawston TE, Riley GP, Gresham GA, Hazleman BL. Rotator cuff degeneration and lateral epicondylitis: a comparative histological study. Ann Rheum Dis. 1994; 53(1):30-4.
- 6. Potter HG, Hannafin JÁ, Morwessel RM, DiCarlo EF, O'Brien SJ, Altchek DW. Lateral epicondylitis: correlation of MR imaging, surgical, and histopathologic findings. Radiology. 1995; 196(1):43-6.
- 7. Regan W, Wold LE, Coonrad R, Morrey BF. Microscopic histopathology of chronic refractory lateral epicondylitis. Am J Sports Med. 1992; 20(6):746-9.
- 8. Dones VC 3rd, Grimmer K, Thoirs K, Suarez CG, Luker J. The diagnostic validity of musculoskeletal

ultrasound in lateral epicondylalgia: a systematic review. BMC Med Imaging. 2014; 14(1):10.

- 9. Edelson G, Kunos CA, Vigder F, Obed E. Bony changes at the lateral epicondyle of possible significance in tennis elbow syndrome. J Shoulder Elbow Surg. 2001; 10(2):158-63.
- 10.Levin D, Nazarian LN, Miller TT, O'Kane PL, Feld RI, Parker L, et al. Lateral epicondylitis of the elbow: US findings. Radiology. 2005; 237(1):230-4.
- 11.Zeisig E, Fahlstrom M, Ohberg L, Alfredson H. A twoyear sonographic follow-up after intratendinous injection therapy in patients with tennis elbow. Br J Sports Med. 2010; 44(8):584-7.
- Sports Med. 2010; 44(8):584-7. 12.Wolf JM, Mountcastle S, Burks R, Sturdivant RX, Owens BD. Epidemiology of lateral and medial epicondylitis in a military population. Mil Med. 2010; 175(5):336-9.
- 13. Jaen-Diaz JI, Cerezo-Lopez E, Lopez-de Castro F, Mata-Castrillo M, Barcelo-Galindez JP, De la Fuente J, et al. Sonographic findings for the common extensor tendon of the elbow in the general population. J Ultrasound Med. 2010; 29(12):1717-24.
 14. van Leeuwen WF, Janssen SJ, Ring D, Chen N.
- 14.van Leeuwen WF, Janssen SJ, Ring D, Chen N. Incidental magnetic resonance imaging signal changes in the extensor carpi radialis brevis origin are more common with age. J Shoulder Elbow Surg. 2016; 25(7):1175-81.