CASE REPORT

Glomus Tumor of Uncertain Malignant Potential in Thumb: A Case Report and Review of Literature

Keivan Rahbari, MD¹; Mahmoud Farzan, MD¹; Hana Saffar, MD²; Amir R. Farhoud, MD³

Research performed at Imam Khomeini Hospital, Tehran, Iran

Received: 13 January 2019

Accepted: 17 February 2019

Abstract

Malignant transformation of glomus tumor is exceedingly rare and most common reported in lower extremity and abdominal viscera. We could find only 6 previous case report of malignant glomus tumor in the hand. Although large and deeply located glomus tumors are considered to be malignant, evidence has shown that most of these cases were clinically benign. These lesions are better considered as glomus tumor of uncertain malignant potential. Due to rarity of malignant glomus tumor, decision for operative treatment must be based on few case reports. In this article we review the literature for malignant glomus tumor of hand and their management, also we report a 49 year-old man with glomus tumor of uncertain malignant potential in thumb who was treated by wide amputation

Level of evidence: IV

Keywords: Bone involvement, Glomus tumor, Malignancy

Introduction

Goriginate from neuromyoarterial structures in the reticular dermis called glomus bodies.Digital glomus tumors consist approximately 1% to 2/6% of all hand tumors and are more commonly seen in middle aged women. In contrast extra digital cases are more common in older men (1).

Malignant transformation of glomus tumors is exceedingly rare. Till now only few cases of malignant glomus tumors of hands were reported in the literature, moreover, only in one case bony involvement has been reported. In current presentation, we reported a case of glomus tumor of uncertain malignant potential in the thumb with severe bony destruction.

Case presentation

A 49 year-old man with history of right thumb episodic severe paroxysmal pain and cold hypersensitivity visited our hand clinic. Pain has started secondary to blunt

Corresponding Author: Amir R. Farhoud, Orthopedics Department, Imam Hospital Complex, Joint Reconstruction Research Center, Tehran University of Medical Sciences, Tehran, Iran Email: am_farhoud@yahoo.com

trauma since three years ago. Past medical history and drug history were unremarkable. He was operated twotimes before final surgery. Three years ago, in first operation we excised the tumor with curettage of distal phalanx lytic lesion but the symptoms were persistent for more two years [Figure 1 A, B]. Therefore, in second operation, we curettage the tumor and filled it with iliac bone graft. Pathology report of both operations indicated on glomus tumor [Figure 1 C, D]. After these two operations the symptoms were still persisting. Physical examination revealed point tenderness, swelling and deformity of the thumb. Other findings were soft tissue mass in volar aspect of distal and proximal phalanges of the thumb with venous engorgement [Figure 1 G, H].No lymphadenopathy was detected. Plain X-ray showed massive destruction of distal phalanx with soft tissue enlargement [Figure 1 E, F]. MRI findings were abnormal soft tissue mass with loss of normal configuration of distal phalanx and encasement of adjacent tendon [Figure 1 I, J].



THE ONLINE VERSION OF THIS ARTICLE ABJS.MUMS.AC.IR

Arch Bone Jt Surg. 2020; 8(1): 117-120. Doi: 10.22038/abjs.2019.35225.1928

http://abjs.mums.ac.ir

THE ARCHIVES OF BONE AND JOINT SURGERY. ABJS.MUMS.AC.IR Volume 8. Number 1. January 2020

Triphasic whole body bone scan by TC 99m-MDP showed intense radiotracer uptake of distal phalanx of the thumb.Chest x ray,abdominopelvic sonography and bone scan didn't show any distant metastasis.Due to two episodes of tumor recurrence and severe functional impairment we decided to treat the patient by amputation of the thumb through middle part of proximal phalanx and cover the stump of amputation with greater dorsal flap instead of palmar flap because A CASE OF GLOMUS TUMOR

soft tissue invasion of tumor in palmar surface was more than dorsal [Figure 1 M, N]. Histopathological sections shows infiltration of a

Histopathological sections shows infiltration of a neoplasm composed of tight convolutes of capillary sized vessels surrounded by collars of round uniform cells with punched out nuclei with mild to moderate atypical and eosinophilia cytoplasm arranged in hemangiopericytoma like pattern with unclear pleomorphic and atypia in some region and infiltrating border [Figure 1K, L]. Mitoticfigures

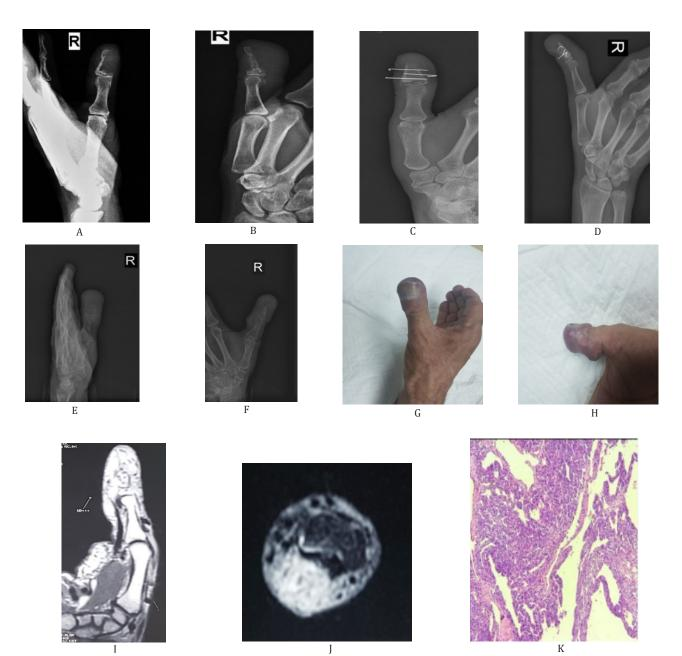

Figure 1. A&B: AP and lateral radiography of thumb before 1st operation. C&D: AP and lateral radiography of thumb after 2nd operation. E&F: AP and lateral radiograph of thumb before last operation. G&H: photography of thumb before last surgery. I&J: MRI of thumb before last surgery. K&L: histopathology of tumor specimen of last surgery (AP: anteroposterior, Lat: lateral, MRI: magnetic resonance imaging).

THE ARCHIVES OF BONE AND JOINT SURGERY. ABJS.MUMS.AC.IR Volume 8. Number 1. January 2020

were scant and no tumor necrosis was identified. All these findings were compatible with glomus tumor of uncertain malignant potential. A margin of amputation was free of tumor and the patient was symptoms free in 6 month follow up.

Discussion

Glomus tumors are benign hamartomas that arise from the normal glomus apparatus, located in subcutaneous tissue. The normal glomus body is a contractile neuromyoarterial receptor that controls blood pressure and temperature by regulating flow in the cutaneous microvasculature (2). Glomus bodies are highly concentrated in the tips of digits especially under the nail, so the tumor is usually in the subungual area.

Distinguishing features of the glomus tumor is the classic triad of symptoms: Hypersensitivity to cold, paroxysmal pain and point tenderness. Ultrasonography and MRI can be a valuable method of imaging to detect glomus tumors.

Malignant transformation of glomus tumors is exceedingly rare and has been often reported in many different anatomic locations such as the lower extremities and abdominal viscera (3). Malignant transformation in the hand is extremely rare. However, hand surgeons should be aware of the possible diagnosis of malignant glomus tumor in the hand. There are only 6 previous reports of malignant glomus tumors in the hand [Table 1].

Wide local excision has traditionally been

A Case of Glomus Tumor

recommended as the adequate treatment, as most malignant glomus tumors are considered to be unlikely to metastasized (4). Although metastasis is an unusual event in malignant glomus tumor, locally aggressive behavior and local recurrence appears to be more common. Histopathologically malignant glomus tumor is defined as those that: 1) have marked nuclear atypia and elevated mitotic rates greater than 5mitosis per 50 high power fields. Or 2) display atypical mitotic figures (5). Classification of glomus tumor with atypical features was showed in table 2.

Although large (greater than 2 cm) and deeply located glomus tumors are considered to be malignant, evidence has shown that most of these cases behave in clinically benign fashion. Therefore, these lesions are better to considered as glomus tumors of uncertain malignant potential. Due to rarity of malignant glomus tumor, operative treatment must be based on few case reports.

In our case report the patient did not fulfill complete criteria of malignant glomus tumor, but due to large size (3cm), cellular atypia and locally recurrence, considered as glomus tumor of uncertain malignant potential so we decided to do wide amputation through proximal phalanx of thumb because of radiographic bony involvement of distal phalanx and soft tissue involvement of volar aspect of distal part of proximal phalanx. In previous case reports only one case had bony involvement of distal phalanx who was operated by ray amputation [Table 1]. Our patient was symptom free 6 months after surgery.

Table 1. Review of previous case reports						
	Authors	locations	Description	Patient age (y)/sex	Kind of operation	metastasis
1	Khoury(6)	Rtthenar area	Malignant Glomus Tumor	48/F	Wide local excision	Multiple lung metastasis
2	Oh(7)	Tip of long finger	Aggressive glomanigiosarcoma	33/F	Ray amputation	No
3	Terada(8)	Lt palm	Malignant glomus tumor	71 M	Wide excision	No
4	Watherington(3)	Thumb	Glomangiosarcoma	30/ M	Wide local excision	No
5	Park(9)	Rt palm 3d web	Glomangiosarcoma	74/F	Excisional biopsy	No
6	Perez(10)	Hypothenar	Glomangiosarcoma	36/F	Local complete excision	No

(F: female, Lt: left, M: male, Rt : right, Y: year)

Table 2. Classification of glomus tumors with atypical features Enzinger and Weiss's Soft Tissue Tumors 6th Edition Adapted from John Goldblum, Sharon Weiss, Andrew L. Folpe: Enzinger and Weiss's Soft Tissue Tumors 6th Edition, Volume 2, Page 760

Classification of glomus tumors with atypical features

Malignant glomus tumor Marked atypia+mitotic activity(>5/50 HPF) or Atypical mitotic figures

Glomus tumor of uncertain malignant potential Superficial location+high mitotic activity(>5/50 HPF) or Large size (>2cm) and/or deep location

Symplastic glomus tumor Lacks criteria for malignant glomus tumor and Marked nuclear atypia only

Glomangiomatosis Lacks criteria for malignant glomus tumor or Glomus tumor of uncertain malignant potential and Diffuse growth resembling angiomatosis with Prominentglomus component

THE ARCHIVES OF BONE AND JOINT SURGERY. ABJS.MUMS.AC.IR Volume 8. Number 1. January 2020

Keivan Rahbari MD¹ Mahmoud Farzan MD¹ Hana Saffar MD² Amir R. Farhoud MD³ 1 Orthopedics Department, Imam Hospital Complex, Tehran University of Medical Sciences, Tehran, Iran A Case of Glomus Tumor

2 Department of Pathology, Cancer Institute, Imam Hospital Complex, Tehran university of Medical Sciences, Tehran, Iran 3 Orthopedics Department, Imam Hospital Complex, Joint

Reconstruction Research Center, Tehran University of Medical Sciences, Tehran, Iran

References

- Lee SK, Song DG, Choy WS. Intravascular glomus tumor of the forearm causing chronic pain and focal tenderness. Case Rep Orthop. 2014; 2014(1):619490.
 Tomak Y, Akcay I, Dabak N, Eroglu L. Subungual
- 2. Tomak Y, Akcay I, Dabak N, Eroglu L. Subungual glomus tumours of the hand: diagnosis and treatment of 14 cases. Scand J Plast Reconstr Surg Hand Surg. 2003; 37(2):121-4.
- 3. Wetherington RW, Lyle WG, Sangueza OP. Malignant glomus tumor of the thumb: a case report. J Hand Surg Am. 1997; 22(6):1098-102.
- 4. Folpe AL, Fanburg-Smith JC, Miettinen M, Weiss SW. Atypical and malignant glomus tumors: analysis of 52 cases, with a proposal for the reclassification of glomus tumors. Am J Surg Pathol. 2001; 25(1):1-12.
- 5. Weiss SW, Goldblum JR, Folpe AL. Enzinger and Weiss's soft tissue tumors. 6th ed. New York: Elsevier Health Sciences; 2013.
- 6. Khoury T, Balos L, McGrath B, Wong MK, Cheney RT,

Tan D. Malignant glomus tumor: a case report and review of literature, focusing on its clinicopathologic features and immunohistochemical profile. Am J Dermatopathol. 2005; 27(5):428-31.

- Oh SD, Stephenson D, Schnall S, Fassola I, Dinh P. Malignant glomus tumor of the hand. Appl Immunohistochem Mol Morphol. 2009; 17(3):264-9.
- Terada T, Fujimoto J, Shirakashi Y, Kamo M, Sugiura M. Malignant glomus tumor of the palm: a case report. J Cutan Pathol. 2011; 38(4):381-4.
- 9. Park JH, Oh SH, Yang MH, Kim NI. Glomangiosarcoma of the hand: a case report and review of the literature. J Dermatol. 2003; 30(11):827-33.
- 10. Pérez de la Fuente T, Vega C, Gutierrez Palacios A, Sanchez Lorenzo J, Gonzalez Sarasua J. Glomangiosarcoma of the hypothenar eminence: a case report. Chir Main. 2005; 24(3-4):199-202.