RESEARCH ARTICLE

Precontoured Locking Plate Treatment in Mid-Shaft Clavicle Fractures: Outcomes and Complications with a Minimun of 2- Years Follow up

Juan Martìn Patiño, MD; Alejandro Felix Rullan Corna, MD; Alejandro Emilio Michelini, MD; Ignacio Abdon, MD; Sandra Denise Hochbaum, MD; Fernando Zicovich Wilson, MD

Research performed at Upper Extremity Unit, Hospital Militar Central, Cosme Argerich, Buenos Aires, Argentina

Received: 23 March 2017

Accepted: 04 March 2018

Abstract

Background: The aim of this study was to evaluate functional outcome and complications with a long term follow up (minimum of 2 years post-operative) in patients with mid-shaft clavicle fractures treated with precontoured locking plates.

Methods: We included 41 patients. Goniometric measurement of shoulder range of motion (ROM) was performed, as well as functional evaluation using the rating scale shoulder of the University of California (UCLA), the Constant scale, score of disability of the arm, shoulder and hand (DASH) and visual analog scale (VAS). Postoperative complications, implants removal rates and new x-rays were analized.

Results: The mean postoperative follow-up was 41.5 (24; 69. SD 13.4) months. Mean shoulder anterior elevation was 168.5° (120; 180. SD 22.9). The average value obtained for abduction was 175.2° (150; 180. SD 27.8), as to internal and external rotations, these were not affected. DASH 1.27% (0%; 25%. SD 4.3), UCLA 33.6 points (20; 35. SD 3.5), Constant 90.5 points (50; 100. SD 11.2) and VAS was 0 in 34 patients (83%). Complications: mild residual pain (3), hypoesthesia of the infraclavicular area (2), and rupture (1) and loosening (1) of the implant. hardware removal due to intolerance (2 cases) and new osteosynthesis due to acute implant rupture (1 case).

Conclusion: Our experience after a mean follow-up of 41.5 months with precontoured locking plates for the treatment of displaced mid-shaft clavicle fractures has shown good functional results, with low complication and reoperation rate.

Level of evidence: IV

Keywords: Clavicle, Complications, Fractures, Hardware removal, Osteosynthesis, Outcomes, Plates

Introduction

C lavicle fractures represent 2.6 to 4 % of all fractures in adults. 18% take place in the lateral third, 2% in the medial third, and the remaining 80% are mid-shaft fractures Of this, about 50% are

Corresponding Author: Juan Martìn Patiño, Upper Extremity Unit Orthopedics and Traumatology Department, Hospital Militar Central, Cosme Argerich, Buenos Aires, Argentina Email: drpatinojm@gmail.com

Arch Bone Jt Surg. 2019; 7(2): 105-111.

displaced (1).

Open reduction and internal fixation with plates and intramedullary nails are the most commonly used options in displaced mid-shaft fractures (1-5). Plates



THE ONLINE VERSION OF THIS ARTICLE ABJS.MUMS.AC.IR

http://abjs.mums.ac.ir

appear to be more popular: different types have been reported, such as tubular plates, dynamic compression plates (DCP), reconstruction plates, and more recently precontoured locking plates. Nevertheless, there is a lack of information about the last ones regarding their long term results such as re-operations and complications after surgical treatment.

The aim of this study is to describe long term functional outcomes and complications in patients with mid-shaft clavicle fractures treated with precontoured locking plates.

Materials and Methods

This study was approved by our institutional ethics committee (Acta no 57)-

This is a retrospective cohort design. Participants were identified in our health record database, in 2015. Inclusion criteria was age over 18 years old and diagnosis of mid-shaft clavicle fractures treated with precontoured locking plates from 2009, when this type of surgery began to be performed, until 2013 to ensure at least 2 years of follow up after surgery. The participants were called by phone to invite them to participate and arrange an interview and a final evaluation visit.

Demografic data, post-operative care and time after surgery, osteosynthesis characteristics, were recorded in the final visit [Table 1].

Physical examination to assess functional evaluation was performed in the visit, and a new x-rays was performed. Previous and postoperative x-rays were compared to measure any complications or associated injuries.

Active shoulder range of motion measurements were performed using a manual goniometer, taking as a reference for maximum anterior elevation and abduction a value of 180° , for internal rotation reaching the interescapular region (7th thoracic vertebrae -T7- : $100^{\circ}/110^{\circ}$) and for external rotation 80° .

For functional evaluation we used the following scores: UCLA Shoulder rating scale, this scale evaluates five different items and total score range between 2-35 (35 is the best outcome possible) (6).

The Constant Shoulder Score (K) measures four domains and range between 0 to 100 (100 is better function) (7).

Table 1. Demographics variables in percentages								
DEMOGRAPHICS VARIABLES								
Age (mean+/-deviation)	33.5+/-12.9							
Gender (%males)	85%							
Affected side (%right)	46%							
Dominant side (%right)	87%							
Follow up (mean+/-deviation)	41.5+/-13.4							
Classification AO (A-B-C)%	(41, 44, 15)							

OUTCOMES AND COMPLICATIONS IN MIDSHAFT CLAVICLE FRACTURES

The Disabilities of Arm, Shoulder and Hand Score (DASH) with optional sport/work items (8), briefly attribute scores of 1 to 5 on 30 items related to functional activities and symptoms in last week; a further optional module contains four items related to disability levels among musicians and athletes. The raw score is then transformed to 0 to 100 (100 maximum disability)

Visual Analog Scale (VAS) for pain is a continuous single item scale, comprised of a horizontal 100 millimeters line. 100 means "worst imaginable pain".

For fracture classification, we used the AO (Arbeitsgemeinschaft fur Osteosynthesefragen) (9). The radiologic evaluation included posterior-anterior clavicle x-rays and 15° cephalic angle x-rays.

Statistical analysis

Categorical variables were described as number and percentage, continuous variables were described as range, mean and standard deviation according to data distribution.

The statistical analysis was performed by using Core Team (2013) and Foundation for Statistical Computing (Vienna, Austria) software.

Results

Population

59 patients met inclusion criteria, 6 of this patients did not accept the interview, 3 couldn't make it because of geographical reasons and 9 did not answer the phone call. Finally, we analyzed 41 patients.

6 women (15%) and 35 men (85%). The mean age was 33.5 (20; 59. SD 12.9) years.

Fractures and associated injuries

Out of the 41 evaluated patients, 19 (46%) had fractures on the right side and 22 (54%) on the left side. 18 (45%) were on the dominant side.

According to the AO Classification system we found 17 type A fractures (eight A1, three A2 and six A3); 18 type B fractures (eleven B1; three B2; four B3); and 6 type C fractures (four C1; one C2; one C3) [Table 1]. There were three patients who presented associated injuries: one presented a liver hematoma and a pulmonary contusion; another one an ipsilateral wrist and 5th metacarpal fracture. The third one presented 1st, 2nd, 3rd and 4th costal arch fractures ipsilateral to the clavicle fracture plus a D7 collapse.

Surgical issues, postoperative care and follow up

Indications for surgical treatment were: comminute fractures, polytraumatized patients, and displaced fracture (define as no cortical contact between the proximal and distal fragments or shortening greater than 20mm, measure by comparative X-rays) [Figures 1; 2].

All osteosynthesis plates used were 3.5 mm diameter holes with option blocked monoaxial screws and cortical screws with the possibility of dynamic compression.

Postoperative care: all patients were instructed in the use of a sling for 15 days, after which passive, active and

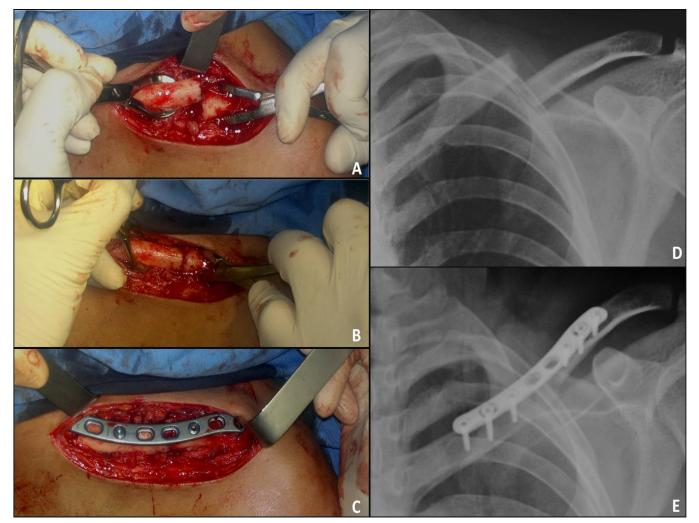

Figure 1. Fracture is exposed through a skin incision following the upper edge of the clavicle (A). Open reduction is performed (B), and the precontoured locking plate is placed on the upper face of the clavicle (C). D and E belong to the pre and postoperative x-rays, respectively.

progressive pendulum exercises were initiated. Lastly, the patients progress to resistance exercises, according to a standardized protocol.

The mean follow-up was 41.5 months (range 24 – 69, SD 13.4).

Functional evaluation

The mean maximum anterior elevation was 168.5° (range $120^{\circ}-180^{\circ}$, SD 22.9), the mean maximum abduction was 175.2° (range $150^{\circ}-180^{\circ}$, SD 27.8) and lastly, the external and internal rotations were not affected (80° and interscapular region respectively) [Table 2].

Mean DASH score was 1.27% (range 0%-25%. SD 4.3). UCLA score had a mean of 33.6 points (range 20-35, SD 3.5). Mean Constant Score was 90.5 (range 50-

100. SD 11.2). VAS evaluation threw a value of 3 in 2% (one patient), of 2 in 2% (one patient), of 1 in 13% (five patients), and of 0 in 83% (thirty-four patients).

Complications and reoperations

None of the patients presented delayed union or non-union. Within the complications registered we found: mild residual pain (3 cases), hypoesthesia or anesthesia of the infraclavicular area (2 cases), implant rupture (1 case). Three patients required reoperation: hardware removal due to intolerance (2 cases) and new osteosynthesis due to acute implant rupture (1 case).

This case of reoperation for rupture and release, was because the patient suffered a new trauma in the immediate postoperative period, and not due to failure of the system's stability or nonunion.

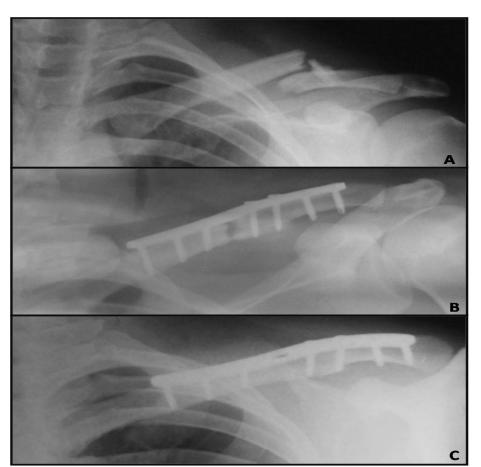

Figure 2. Preoperative (A), immediate postoperative (B) and one year postoperative (C) x-rays.

MID-SI PLATE	-	FT CLAVICLE FRACTURES TREATED WITH PRECONTOURED LOCKING							FUNCTIONAL EVALUATION					
N°		DASH		CONSTANT Dom	UCLA Classification		DASH		CONCTANT		VAS			
	Age	Gender	Side			Follow up	Gral	Work	Sport	- CONSTANT	UCLA			
1	21	М	Ι	D	A1	29m	0.0	0.0	0.0	92.0	33.0	0		
2	24	М	D	D	C1	52m	0.0	0.0	0.0	92.0	33.0	0		
3	59	М	D	D	C1	28m	0.0	0.0	0.0	100.0	35.0	0		
4	23	М	Ι	D	B1	64m	0.0	0.0	0.0	92.0	33.0	0		
5	21	М	D	D	B1	28m	0.0	0.0	0.0	92.0	33.0	1		
6	51	М	Ι	D	A2	44m	25.0	25.0	25.0	50.0	20.0	0		
7	45	М	D	D	A3	31m	0.0	0.0	0.0	89.0	25.0	0		
8	20	М	Ι	Ι	B2	61m	0.0	0.0	0.0	92.0	33.0	0		
9	59	М	Ι	D	B1	31m	0.0	0.0	0.0	92.0	33.0	0		
10	38	М	D	D	B1	24m	0.0	0.0	0.0	92.0	33.0	0		
11	41	М	D	D	B2	52m	0.0	0.0	0.0	90.0	30.0	0		
12	20	F	Ι	D	B1	41m	10.0	10.0	10.0	63.0	60.0	2		

Contin	uous of Tab	ole 2.										
13	24	М	Ι	D	A1	31m	0.0	0.0	0.0	92.0	33.0	0
14	22	М	Ι	D	A3	24m	0.8	0.0	0.0	100.0	3.0	0
15	49	F	Ι	D	A1	36m	0.0	0.0	0.0	100.0	35.0	0
16	53	М	Ι	Ι	B1	26m	0.0	0.0	0.0	92.0	55.0	0
17	59	F	D	D	A3	34m	4.0	18.0	40.0	63.0	60.0	1
18	32	М	D	D	B2	56m	0.0	0.0	0.0	92.0	33.0	0
19	21	М	Ι	D	A2	32m	0.0	0.0	0.0	100.0	35.0	0
20	20	М	Ι	D	B1	31m	0.0	0.0	0.0	92.0	33.0	0
21	22	М	D	Ι	C2	27m	7.5	0.0	0.0	100.0	33.0	3
22	26	М	Ι	D	C1	37m	0.0	0.0	0.0	92.0	33.0	0
23	22	М	Ι	D	A3	43m	0.0	0.0	0.0	92.0	33.0	0
24	23	М	Ι	D	A3	30m	0.0	0.0	0.0	92.0	33.0	0
25	21	М	D	D	A1	31m	0.0	0.0	0.0	100.0	33.0	0
26	36	М	Ι	D	A1	39m	0.0	0.0	0.0	92.0	33.0	0
27	31	М	D	D	В3	29m	0.0	0.0	0.0	92.0	33.0	0
28	25	М	D	D	A2	38m	0.0	0.0	0.0	100.0	35.0	0
29	27	F	Ι	D	B1	38m	0.0	0.0	0.0	100.0	35.0	0
30	51	М	D	D	B1	61m	0.0	0.0	0.0	92.0	33.0	0
31	28	М	D	D	В3	42m	0.0	0.0	0.0	92.0	33.0	1
32	24	М	D	Ι	В3	53m	0.0	0.0	0.0	92.0	33.0	0
33	37	М	Ι	D	C1	67m	0.0	0.0	0.0	100.0	33.0	0
34	34	М	Ι	D	B1	54m	0.0	0.0	0.0	92.0	33.0	0
35	51	F	D	Ι	A1	24m	4.0	4.0	4.0	80.0	29.0	0
36	39	М	Ι	D	B3	44m	0.0	0.0	0.0	100.0	35.0	0
37	20	М	D	D	A3	58m	0.8	8.0	8.0	62.0	25.0	0
1												

С3

A1

B1

A1

58m

69m

56m

51m

0.0

0.0

0.0

0.0

0.0

0.0

0.0

0.0

THE ARCHIVES OF BONE AND JOINT SURGERY. ABJS.MUMS.AC.IR Volume 7. Number 2. March 2019

Discussion

30

34

55

38

F

М

Μ

М

38

39

40

41

Osteosynthesis in displaced clavicle fractures has demonstrated fewer complications than non-operative treatment (1, 10-15).

I

I

D

D

D

D

D

D

The current trend for the treatment of displaced midshaft clavicle fractures is ORIF. Some publications focus their analysis of effectiveness of the use of osteosynthesis in different scenarios: working population compensation, the different surgical approaches, the site of placement of the plate, different types of plates or different osteosynthesis techniques (16-22).

However, there is a lack of data about long term outcomes with the use of precontoured locking plates, since in most publications follow up is less than one year. The scores in functional tests of the 41 patients

included in our study with three and a half years follow

0.0

0.0

0.0

0.0

92.0

92.0

100.0

92.0

33.0

33.0

35.0

33.0

1

0

0

1

OUTCOMES AND COMPLICATIONS IN MIDSHAFT CLAVICLE FRACTURES

up, were similar to other studies with shorter follow-up. Zhang et al in 2016 involved 15 patients with acute fractures in which "Minimally invasive plate osteosynthesis" was performed, obtaining a Constant score of 99, mean DASH score of 3.8 but with only 16.5 months follow up, no results are analyzed in relation to the parameters mentioned above (16).

Campochiaro investigated 68 clavicle fractures with 24.1 months of follow up (range 7-51) (2), obtaining the following results: a 4.1 value for DASH score, and excellent results in Constant Score (94.1) but 24% of the patients were untraceable at follow-up, and lateral clavicular fractures were also included in the analysis.

Recently, Ranalletta et al. obtained satisfactory clinical values using precontoured locking plates for the treatment of mid-shaft clavicle fractures: 1.8 for DASH Score, and 97.8 for Constant Score; however, follow up was not long (23.6 \pm 10.7 months) (4). While our sample is lower, it has a longer follow up with similar results (1.27 for DASH and 90.5 for Constant). Moya et al, evaluated 34 patients with a mean follow up of 25 months (range 6-54 months) where patients achieved a mean Constant score of 85 (23).

The percentage of hardware removal due to irritation of soft tissue in our patients with a minimum of 2 years of follow-up, was only 4.86% (2 cases). Markedly lower than other series like Hulsman et al who compared the complication among top placement (68%) and anteriorinferior (51%) and Shon et al who found 15% of this complication (17,19).

Moreover, the rate of re-operations in our series (7.31%), total complications (17.07%) and the non-consolidation (0%) were similar to other series (4,19,24) and markedly lower than others such as 105 cases of Fridberg and cols, who followed part of patients within a year, and found a 23% rate of complications and 34% of reoperations. No functional patient data was available (25).

This study's limitations include its retrospective nature and the number of cases.

On the other hand, the positive aspects of this study include a final visit with a minimum of 2 years of followup.

Our experience with precontoured locking plates has shown excellent functional results, with a low rate of complications in different types of mid-shaft fractures. OUTCOMES AND COMPLICATIONS IN MIDSHAFT CLAVICLE FRACTURES

The need for reoperation has been minimal, and we haven't observed non-union in these series.

This is why we consider the use of precontoured locking plates for surgical treatment of different types of midshaft clavicle fractures as a valid and proper treatment choice for this injury.

Patient consent

This study was approved by our institutional ethics committee (Acta no 57)- All procedures performed involving human participants were in accordance with the ethical standards of the institutional research committee and with the 1964 Helsinki declaration and its later amendments or comparable ethical standards. We were waived of informed consent as a retrospective study.

Disclosure: The authors declare that they have not conflict of interest to declare.

Juan Martìn Patiño MD Alejandro Felix Rullan Corna MD Alejandro Emilio Michelini MD Ignacio Abdon MD Sandra Denise Hochbaum MD Fernando Zicovich Wilson MD Upper Extremity Unit Orthopedics and Traumatology Department, Hospital Militar Central, Cosme Argerich, Buenos Aires, Argentina

References

- 1. Altamimi SA, McKee MD. Nonoperative treatment compared with plate fixation of displaced midshaft clavicular fractures. Surgical technique. J Bone Joint Surg Am. 2008; 90(Suppl 2):1-8.
- Surg Am. 2008; 90(Suppl 2):1-8.
 Campochiaro G, Tsatsis C, Gazzotti G, Rebuzzi M, Catani F. Displaced mid-shaft clavicular fractures: Surgical treatment with a pre-contoured angular stability plate. Musculoskelet Surg. 2012; 96(Suppl):S21-6.
 Cho CH, Song KS, Min BW, Bae KC, Lee KJ. Operative
- Cho CH, Song KS, Min BW, Bae KC, Lee KJ. Operative treatment of clavicle midshaft fractures comparison between reconstruction plate and reconstruction locking compression plate. Clin Orthop Surg. 2010; 2(3):154-9.
- Ranalletta M, Rossi LA, Bongiovanni SL, Tanoira I, Piuzzi NS, Maignon G. Surgical treatment of displaced midshaft clavicular fractures with precontoured plates. J Shoulder Elb Surg. 2015; 24(7):1036-40.
- plates. J Shoulder Elb Surg. 2015; 24(7):1036-40.
 Smekal V, Irenberger A, Struve P, Wambacher M, Krappinger D, Kralinger FS. Elastic stable

intramedullary nailing versus nonoperative treatment of displaced midshaft clavicular fractures-a randomized, controlled, clinical trial. J Orthop Trauma. 23(2):106-12.

- Amstutz HC, Sew Hoy AL, Clarke IC. UCLA anatomic total shoulder arthroplasty. Clin Orthop Relat Res. 1981; 155(1):7-20.
- 7. Constant CR, Murley AH. A clinical method of functional assessment of the shoulder. Clin Orthop Relat Res. 1987; 214(1):160-4.
- 8. Ellis G. Oxford outcomes. Oxford, UK: Institute for Work & Health; 2006.
- 9. Muller ME, Allgöwer M. Manual of internal fixation: techniques recommended by the AO-ASIF Group. 3rd ed. Berlin: Springer-Verlag; 1995.
- 10. Martetschläger F, Gaskill TR, Millett PJ. Management of clavicle nonunion and malunion. J Shoulder Elbow Surg. 2013; 22(6):862-8.
- 11. Mckee RC, Whelan DB, Schemitsch EH, Mckee MD.

Operative versus nonoperative care of displaced of randomized clinical trials. J Bone Joint Surg Am. 2012; 94(8):675-84.

- 12. Wijdicks FJ, Van der Meijden OA, Millett PJ, Verleisdonk EJ, Houwert RM. Systematic review of the complications of plate fixation of clavicle fractures. Arch Orthop Trauma Surg. 2012; 132(5):617-25.
- Arch Orthop Trauma Surg. 2012; 132(5):617-25.
 13. Millett PJ, Hurst JM, Horan MP, Hawkins RJ. Complications of clavicle fractures treated with intramedullary fixation. J Shoulder Elbow Surg. 2011; 20(1):86-91.
- 14.Xu CP, Li X, Cui Z, Diao XC, Yu B. Should displaced midshaft clavicular fractures be treated surgically? A meta-analysis based on current evidence. Eur J Orthop Surg Traumatol. 2013; 23(6):621-9.
- 15.Xu J, Xu L, Xu W, Gu Y, Xu J. Operative versus nonoperative treatment in the management of midshaft clavicular fractures: a meta-analysis of randomized controlled trials. J Shoulder Elbow Surg. 2014; 23(2):173-81.
- 16. Zhang Y, Xu J, Zhang C, Sun Y. Minimally invasive plate osteosynthesis for midshaft clavicular fractures using superior anatomic plating. J Shoulder Elbow Surg. 2016; 25(1):7-12.
- 17. Hulsmans MH, Van Heijl M, Houwert RM, Timmers TK, Van Olden G, Verleisdonk EJ. Anteroinferior versus superior plating of clavicular fractures. J Shoulder Elbow Surg. 2016; 25(3):448-54.
- 18.Melean PA, Zuniga A, Marsalli M, Fritis NA, Cook ER, Zilleruelo M, et al. Surgical treatment of displaced middle-third clavicular fractures: a prospective, randomized trial in a working compensation population. J Shoulder Elbow Surg. 2015;

OUTCOMES AND COMPLICATIONS IN MIDSHAFT CLAVICLE FRACTURES

24(4):587-92.

- 19. Sohn HS, Kim WJ, Shon MS. Comparison between open plating versus minimally invasive plate osteosynthesis for acute displaced clavicular shaft fractures. Injury. 2015; 46(8):1577-84.
- 20. Jiang H, Qu W. Operative treatment of clavicle midshaft fractures using a locking compression plate: comparison between mini-invasive plate osteosynthesis (MIPPO) technique and conventional open reduction. Orthop Traumatol Surg Res. 2012; 98(6):666-71.
- 21. Zhang B, Zhu Y, Zhang F, Chen W, Tian Y, Zhang Y. Meta-analysis of plate fixation versus intramedullary fixation for the treatment of mid-shaft clavicle fractures. Scand J Trauma Resusc Emerg Med. 2015; 23(1):27.
- 22. Little KJ, Riches PE, Fazzi UG. Biomechanical analysis of locked and non-locked plate fixation of the clavicle. Injury. 2012; 43(6):921-5.
- 23. Moya E, Lamas Č, Almenara M, Proubasta I. Surgical treatment of diaphyseal and comminuted fractures of the clavicle using a low profile anatomical plate. Rev Esp Cir Ortop Traumatol. 2012; 56(2):127-31.
- 24. Ashman BD, Slobogean GP, Stone TB, Viskontas DG, Moola FO, Perey BH, et al. Reoperation following open reduction and plate fixation of displaced mid-shaft clavicle fractures. Injury. 2014; 45(10):1549-53.
- 25. Fridberg M, Ban I, Issa Z, Krasheninnikoff M, Troelsen A. Locking plate osteosynthesis of clavicle fractures: complication and reoperation rates in one hundred and five consecutive cases. Int Orthop. 2013; 37(4):689-92.